

LJMU Research Online

Ahmed, KA-A, Jabbar, AAJ, Galali, Y, Al-Qaaneh, AM, Akçakavak, G, Salehen, NA, Hassan, RR, Mothana, RA, Abdulla, MA, Fantoukh, Ol, Hasson, S and Hawwal, MF

Cumin (Cuminum cyminum L.) seeds accelerates wound healing in rats: Possible molecular mechanisms

http://researchonline.ljmu.ac.uk/id/eprint/23339/

Article

Citation (please note it is advisable to refer to the publisher's version if you intend to cite from this work)

Ahmed, KA-A, Jabbar, AAJ, Galali, Y, Al-Qaaneh, AM, Akçakavak, G, Salehen, NA, Hassan, RR, Mothana, RA, Abdulla, MA, Fantoukh, Ol, Hasson, S and Hawwal, MF (2024) Cumin (Cuminum cyminum L.) seeds accelerates wound healing in rats: Possible molecular mechanisms. Skin Research &

LJMU has developed LJMU Research Online for users to access the research output of the University more effectively. Copyright © and Moral Rights for the papers on this site are retained by the individual authors and/or other copyright owners. Users may download and/or print one copy of any article(s) in LJMU Research Online to facilitate their private study or for non-commercial research. You may not engage in further distribution of the material or use it for any profit-making activities or any commercial gain.

The version presented here may differ from the published version or from the version of the record. Please see the repository URL above for details on accessing the published version and note that access may require a subscription.

For more information please contact researchonline@ljmu.ac.uk

http://researchonline.ljmu.ac.uk/

http://researchonline.ljmu.ac.uk/

DOI: 10.1111/srt.13727

ORIGINAL ARTICLE

WILEY

Cumin (*Cuminum cyminum* L.) seeds accelerates wound healing in rats: Possible molecular mechanisms

Khaled Abdul-Aziz Ahmed¹ | Ahmed A. J. Jabbar² | Yaseen Galali^{3,4} | Ayman M. Al-Qaaneh⁵ | Gökhan Akçakavak⁶ | Nur Ain Salehen⁷ | Rawaz Rizgar Hassan⁸ | Ramzi A. Mothana⁹ | Mahmood Ameen Abdulla¹⁰ | Omer I. Fantoukh⁹ | Sidig Hasson¹¹ | Mohammed F. Hawwal⁹

¹Department of Medical Laboratory Sciences, Faculty of Allied Medical Sciences, Al-Ahliyya Amman University, Amman, Jordan

²Department of Medical Laboratory Technology, Erbil Technical Health and Medical College, Erbil Polytechnic University, Erbil, Iraq

³Department of Food Technology, College of Agricultural Engineering Sciences, Salaheddin University-Erbil, Erbil, Kurdistan Region, Iraq

⁴Department of Nutrition and Dietetics, Cihan University-Erbil, Erbil, Iraq

⁵Department of Allied Health Sciences, Al-Balqa Applied University (BAU), Al-Salt, Jordan

⁶Department of Pathology, Faculty of Veterinary Medicine, Aksaray University, Aksaray, Turkey

⁷Department of Biomedical Sciences, Faculty of Medicine, University of Malaya, Kuala Lumpur, Malaysia

⁸Department of Medical Laboratory Science, College of Science, Knowledge University, Erbil, Iraq

⁹Department of Pharmacognosy, College of Pharmacy, King Saud University, Riyadh, Saudi Arabia

¹⁰Department of Medical Analysis, Faculty of Applied Science, Tishk International University-Erbil, Erbil, Iraq

¹¹School of Pharmacy and Biomolecular Sciences, Liverpool John Moores University, Liverpool, UK

Correspondence

Ahmed A. J. Jabbar, Department of Medical Laboratory Technology, Erbil Technical Health and Medical College, Erbil Polytechnic University, Erbil, Iraq. Email: ahmed.abuljabbar@epu.edu.iq

Funding information King Saud University, Grant/Award Number: RSP2024R119

Abstract

Wound healing is a complex, intricate, and dynamic process that requires effective therapeutic management. The current study evaluates the wound healing potentials of methanolic extract of *Cuminum cyminum* L. seeds (CCS) in rats. Sprague Dawley (24) rats were distributed into four cages, wounds produced on the back of the neck, and received two daily topical treatments for 14 days: A, rats received normal saline; B, wounded rats treated with intrasite gel; C and D, rats received 0.2 mL of 250 and 500 mg/kg of CCS, respectively. After that, wound area and closure percentage were evaluated, and wound tissues were dissected for histopathological, immunohistochemical, and biochemical examinations. Acute toxicity trials of methanolic extract of CCS showed the absence of any physiological changes or mortality in rats. CCS application caused a significant reduction in wound size and a statistically elevated percentage of wound contraction than those of vehicle rats. CCS treatment caused significant up-regulation of collagen fiber, fibroblasts, and fewer inflammatory cells (inflammation) in granulation tissues. TGF- β 1 (angiogenetic factor) was significantly

This is an open access article under the terms of the Creative Commons Attribution-NonCommercial-NoDerivs License, which permits use and distribution in any medium, provided the original work is properly cited, the use is non-commercial and no modifications or adaptations are made. © 2024 The Authors. *Skin Research and Technology* published by John Wiley & Sons Ltd.

more expressed in CCS-treated rats in comparison to normal saline-treated rats; therefore, more fibroblasts transformed into myofibroblasts (angiogenesis). CCS-treated rats showed remarkable antioxidant potentials (higher SOD and CAT enzymes) and decreased MDA (lipid peroxidation) levels in their wound tissue homogenates. Hydroxyproline amino acid (collagen) was significantly up-regulated by CCS treatment, which is commonly related to faster wound closure area. The outcomes suggest CCS as a viable new source of pharmaceuticals for wound treatment.

KEYWORDS

antioxidants, Cuminum cyminum L., histology, immunohistochemistry, wound

1 INTRODUCTION

Skin is well known as the largest human organ that constitutes about 3/20 fraction of adult body weight. The skin is considered the layer between two separate environments (body and outside environment), maintains body temperature, and prevents water loss, and microbial penetration.¹ Skin as in the case of most organs composed of outer epidermis contains keratinocytes, Langerhans cells, and melanocyte cells; the dermis (middle layer) contains immune cells, blood vessels, fibroblasts, extracellular matrix (ECM), and skin appendages that nourish and supports the skin; hypodermis (innermost layer) contains numerous adipocytes, stores energy, aids in dermal growth, serves as connector between the skin layers and the connective tissue below it.² Skin is composed of dense lymphatic vessels and lymph capillaries that are innervated horizontally below the epidermis, followed by collector vessels deep down in the dermal laver and collecting lymphatic vessels in the subcutaneous fat layer. The lymphatic vessels are joined with local lymph node drainage of the skin and then connect with the regional sentry lymph nodes before reaching the thoracic duct.³ Although human skin can repair itself spontaneously to regain its structure and functional characteristics, wound care and management remain an important necessity to avoid infection, ameliorate pain, and desiccation, protect the wound area, accelerate skin tissue repair, and avoid scars, mainly in chronic, wide open, and burn wounds.⁴ The data record of 2014 revealed 17.2 million acute wound cases visiting US hospitals.⁵ Recent statistics showed that about 1%-2% of the people living in industrialized countries (more developed) have chronic wounds.⁶ The duration and cruelty of the wound healing process be can associated with numerous factors, patient's history of diseases, aging, diabetic ulcers, pressure ulcers, inappropriate treatment, and vascular ulcers, which were also correlated with increased morbidity and mortality rates. The global industrial market for wound products is rapidly rising reaching almost 12\$ billion in 2020 and is expected to reach 18.7\$ billion by 2027.

The pharmaceutical production provides numerous drug synthetics for wound management and wound contraction, but most of them does not fulfill desired intention and often come with many side effects. While, natural products and plant-derived active ingredients can serve as effective, safe, and inexpensive alternatives for

faster wound-healing action. Chemical therapeutics for wound contraction constitute only 1%–3% of Western Pharmacopoeia compared to nearly 30% of plant-based active ingredients, indicating the significant potential of natural products in this context. Moreover, herbal medicine has been utilized as therapeutic alternatives for wound curing because of its increased efficiency and reduced side effects. Plantbased products were extensively used as therapeutic solutions by 65% of the world population and by 80% of people living in developed countries.⁷ Therefore, the examination and providing scientific background for plants with ethnopharmacological utilization for skin disorders has been doubled in the last few decades in various distinct geographical areas, the Balkans,⁸ China,⁹ Iraq,¹⁰ Saudi Arabia,¹¹ and Iran.¹² In particular, the Flora and ethnobotany studies conducted in nearby regions of Erbil, Iraq (Ballakayati, Shaqlawa, and Rawanduz) and Sulaimani, Iraq (Hawraman and Çuar gurne) have detailed the utilization forms, local names, and medicinal purposes of numerous naturally growing traditional plants. Cuminum cyminum (local name, Zeera), as traditional therapeutics has been utilized for health purposes (wound management, Colitis, menstrual irregularities, Hairsutism, Provoking lactation, Carminative) in middle east countries including Iran, Turkey, and Irag).¹³⁻¹⁶

Cuminum cyminum L. (cumin) is an annual aromatic plant species belonging to Apiaceae family. The cumin seeds have a strong taste that has been utilized as a food spice by many nations. Phytochemical analysis revealed several chemicals as main constituents of cumin seeds including γ -terpinene, ρ -cymene, β -pinene, and cuminaldehyde (4-isopropylbenzaldehyde); these compounds were associated with numerous biological potentials.^{17,18} Cumin (Cuminum cyminum) is well-document as rich source of terpenes, phenolic, and flavonoids.¹⁹ Nonetheless, Umbelliferae family has shown a variety of chemical compounds bearing some important bioactivities.¹⁷ Previously, a detailed phytochemical study revealed the chemical profile of Cumin seeds, which mainly included flavonoids, coumarins, alkaloids, saponins, tannins, vitamins, and minerals.²⁰ Moreover, organic acids such as propionic, oxalic, aspartic, tartaric, and maleic acids can be detected in the extracts of CCS. These phytochemicals have majorly correlated with their biological potentials, antioxidants,²¹ hypoglycemic,²² anti-inflammatory.²³ A short study on the woundhealing effect of CCS showed the significant potential of these plants

in accelerating the healing process of incision, excision, and granuloma wounds. $^{\rm 24}$

Traditionally, cumin seeds have been ingested as Ayurvedic medicine for many health disorders, including diarrhea, jaundice, dyspepsia, carminative, and as antispasmodic agents.²⁵ Recently scientists have shown significant efficacy of this plant organ as anti-radical,²⁶ anti-inflammatory,²³ and anti-diabetic.²² Ethnobotanical research also reported that people have utilized cumin seeds for wound healing and swollen skin by mixing and melting it with animal fat utile becomes greasy and applies it on injured areas.¹³ Here, the present procedure designed to investigate the wound healing actions of *Cuminum cyminum* L. (cumin) in rats by different biochemical and immhunohistochemical techniques.

2 | MATERIAL AND METHODS

2.1 | Plant preparation

Cuminum cyminum L. seeds (CCS) were gathered on Safeen Mountain, Shaqlawa district, Iraq. The plant species were authenticated by Prof. Abdullah Sardar at the College of Education, Salahaddin University-Erbil were air-dried and powered to a coarse powder. The powder transferred into ethanol: water (7:3 ratio) at incubated (60°C) in an ultrasonic bath at room temperature (2 h). The rotary evaporator (40°C) was used to separate the extract solution. The solution moved into a rotary vacuum evaporator to eliminate the solvent. After freeze-drying, the extract was kept in a vacuum desiccator for later analysis.²⁷

2.2 Chemicals

The intrasite gel purchased commercially (Sigma Ald-rich, China), which was used as standard therapeutic for skin injury containing polymer (2.3%), carboxymethyl cellulose (CMC), and propylene (20%). CCS was dissolved by 10% Tween 20 and poured into dark vials for the acute toxicity and wound experiment.

2.3 Ethic approval

The laboratory handling of animal rats was following the international regulations for animal care set by National scientific instructions.²⁸ The study protocol approval by the Tishk International University (No. 12, 19/11/2023, M.A.A.).

2.4 | Acute toxicity trial

The toxicity trial was in accordance with standards set by OECD-423.²⁹ Briefly, thirty-six Sprague Dawley rats (equal number from both genders in 7–8 ages), weighted 180–200 g, were randomly grouped in three cages: A, normal rats without any treatment; B, rats ingested orally 2 g/kg of CCS; C, rats ingested 5 g/kg of CCS. Prior to supplementation, rats were fasted for overnight and after supplementation, water and food were removed for 3–4 h. The procedure of behavioral observation began after 30 min of supplementation procedure and continued for 24 h for any possible sign of toxicity and physical changes (Mild tremors, frightened, eye color, and shortness of breath).³⁰ The physiological properties including respiration, skin piloerection, salivation, locomotion, and exopthalmus were also compared between normal and CCS-treated rats. On day 15th, rats had an overdose of xylazine and ketamine in 3 mg/kg and 30 mg/kg, respectively, and were sacrificed. Organs were analyzed by histopathological techniques and intercadinal blood samples analyzed for biochemical contents.³¹

2.5 | Wound healing experiment

2.5.1 | Wound excision

Twenty-Four rats (Sprague Dawley) were arbitrary clustered in four cages (6 rats each). For the adaptation purposes, rats were placed in mesh wire cages with full access to tap water and a standard diet (rat pellet) for 7 days. After that, all rats received a small dose of xylazine and ketamine in 12.5 mg/kg, 87.5 mg/kg, respectively, and shaved their dorsal neck and disinfected with 70% alcohol. An equal cut precise cut (2.00 cm, diameter) was created on each rat's dorsal neck by using a round seal³² (Figure 1). Then, the rats received different treatments on their dorsal neck twice daily:

A, rats had topical treatment of normal saline (0.2 mL). B, rats had topical intrasite gel therapy (0.2 mL). C, rats had 0.2 mL of 250 mg/kg of CCS. D, rats had 0.2 mL of 500 mg/kg of CCS.

The closure area of wounds was estimated by labeling it in square millimeters. The closure area of wounds was determined at different periods (at 0, 5, 10, and 15 days after excision). The wound closure percentage and epithelialized areas were estimated by using a marker, transparency, paper squares, and graph paper (1 mm²) paper after delivery of partial anesthesia (0.1 mL/20 g) through intraperitoneal injections.³³ The closure percentage calculated as follows:

Closure % = [(WA on day 0 – WA on specific day X)/(WA on day 0)] $\times 100$

After the estimation of recovered wound area, the experimental rats were given an overdose of 3 mg/kg xylazine and 30 mg/kg ketamine) on day 15 and sacrificed. The skin pieces from recovered wound area were excised and analyzed by different histopathological assays. The blood samples were taken into biochemical evaluations.³⁴

4 of 14 | WILEY

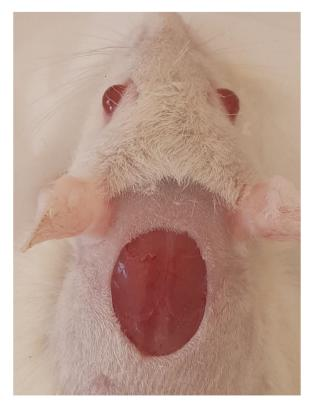

FIGURE 1 Excisional cut on dorsal neck was created in all rats at day 0.

2.5.2 | Histology of wound tissues

The recovered skin tissues were investigated by using different tissue staining techniques. The precise newly generated skin pieces transferred into fixed in 10% phosphate-buffered formalin. The healed tissues transferred into an automated machine for tissue paraffinization, fixation, dehydration, clearing, and infiltration. Sections (5 μ m) of skin tissue were fixed on slides followed by a staining procedure utilizing Hematoxylin, Eosin, and Masson's trichrome). After incubation for overnight, the microscopic (Nikon) evaluation of slides performed for any possible histological alterations, deposition of collagen, inflammatory cell infiltration, proliferation of fibroblast, epithelialization, and neovascularization.³²

2.5.3 | Immunohistochemistry

The present immunohistochemical analysis followed the streptavidinbiotin technique as scientists explained. The immunohistochemical secretion in healed tissues was determined following streptavidinbiotin procedure.³⁵ Briefly, blocking of endogenous peroxidase with 3% hydrogen peroxide and methanol for 10 min. The mixture was kept for overnight in the incubator (room temperature) in combination with TGF- β (Clone sc-146) diluted antibody 1:50 following the factory's protocols. After slide preparation, slides transferred into incubation (120 min) along with the biotinylated 2nd antibody and streptavidinperoxidase. The slides were colored with Mayer's hematoxylin as counterstained and examined under microscope.

2.5.4 | Enzyme activity in skin homogenate

The repaired wound tissues were homogenized by utilizing a Teflon homogenizer (Polytron, Germany) at 4°C. The mixture was transferred into centrifuge (4,500 rpm at 4°C) for 15 min. The supernatants were separated for the SOD, CAT, and MDA determination by using ELISA) kits according to instructions mentioned by producer's Company. Kits for evaluating the antioxidant enzymes and MDA content were purchased commercially (Sigma Aldrich, China).³⁶ For Hydroxyproline evaluation, the skin tissue mixture was centrifuged at 4500 rpm for 15 min at 4°C to obtain the supernatant. The separated supernatant evaluated for the amount of hydroxyproline (HXP) content by using a commercially available ELISA kit, according to the instrument catalog (Sigma Aldrich, China). The entire step-by-step procedure including precision, specificity, optimization, and reproducibility can be found elsewhere.³²

2.6 | Statistical analysis

The data outcomes are shown as mean \pm SEM after triplicate calculations. The statistical evaluation was performed using different methods including one-way analysis (ANOVA, SPSS software) and Graph Pad Prism 9.0. Values were found significant at P < 0.05.

3 | RESULTS

3.1 Acute toxicity

The current study revealed the safety of a methanolic extract of CCS ingestion (2 and 5 g/kg) for 14-day. The observation of rats every 8 h has not detected any abnormal behavior or physiological alteration in rats. The present oral supplementation of CCS did result in any toxic signs (restlessness, pain, wound area bite, convulsion, and irritation) in rats. CCS-treated rats functioned very normally throughout the procedure and they ingested an equal amount of feed intake and body weight compared to that of normal controls. The dissected liver and kidney organs from supplemented and normal rats had similar histological profiles of their tissues as seen in Figure 2. The biochemical evaluation of serum specimens revealed non-significant changes vehicle and CCS-treated rats (Available on request).

3.2 | Wound experiment

3.2.1 | Wound size and closure percentage

The present study found a significant healing effect of CCS in both utilized doses 250 and 500 mg/kg as shown in Table 1. As illustrated in

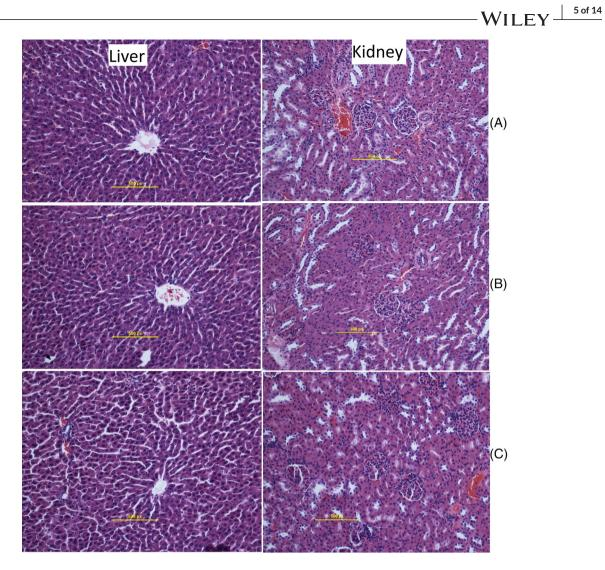

FIGURE 2 Effect of methanolic extract of CCS on rats in acute toxicity trial. (A) Vehicle rats; (B) low (2 g/kg) dose of CCS extract; (C) high (5 g/kg) dose of CCS extract.

TABLE 1	Effect of CCS on the percentage (%) cured wounds in rats.
---------	---

Wound area (mm ²)		Day 5	Wound area (mm ²)	Dav 10	Wound area (mm ²)	Day 15	
Clusters	Day 0	Day 5	closure (%)	Day 10	closure (%)	Day 15	closure (%)
А	240 ± 0.56	158.34 ± 2.1°	34	88.43 ± 0.34	63.16 ^b	44.21 ± 0.9	81.57 ^b
В	240 ± 0.46	88.20 ± 1.43^{a}	63.25	33.67 ± 1.3^{a}	85.97ª	$12.0 \pm 1.0^{*}$	95ª
С	240 ± 0.44	95.2 ± 1.20^{b}	60.33	46.32 ± 1.2^{b}	80.7ª	$21.2 \pm 0.8^{*}$	91.16ª
D	240 ± 0.66	93.54 ± 1.14^{b}	61.02	41.0 ± 1.2^{b}	82.91 ^a	15.9 ± 0.78*	93.37 ^a

^aRats had normal saline.

^bRats had topical treatment of intrasite gel (reference).

^{c,d} Rats had topical treatment of 250 and 500 mg/kg of CCS. Similar superscript on values within same column indicates non-significant at P < 0.05.

Figures 3, 4, and 5, different rates of skin recovery were found between groups, however, only intrasite gel or CCS treatments caused significant wound healing effects after 5, 10, and 15 days of application. Rats treated with intrasite gel had significant curing signs and their

skin recovered more rapidly than that of gum acacia (vehicle) or CCStreated groups throughout the procedure. CCS treatment (500 mg/kg) had less wound area after 5, 10, and 15 days of trial in comparison to normal saline-treated rats (Figures 3, 4, and 5). After 14 days of

WILEY

FIGURE 3 The dorsal neck injury on day five after excision. (A) Vehicle rats had 0.2 mL of normal saline; (B) rats treated with 0.2 mL of intrasite gel had smaller wound size compared to other groups; (C and D) Rats treated topically with 0.2 mL of 250 and 500 mg/kg of CCS shows smaller wound size (mm²) and higher percentages of wound contraction in compare normal saline-treated rats.

applications, the closer percentages of wounds were remarkably higher (93.37%) in rats received 500 mg/kg of CCS than that (81.57%) of vehicle rats, but the values were very much comparable to that (95% and 91.16%) of intrasite gel or 250 mg/kg CCS-treated rats, respectively (Table 1 and Figure 5).

Gross morphology results showed that the percentage of cured wounds in the gum acacia-treated rats (A) was significantly lower during all periods of the procedure compared to that of CCS and intrasite gel-treated rats (Figures 3, 4 and 5). Rats addressed topically with 0.2 mL of 250 and 500 mg/kg CCS had faster wound skin repair during all periods of measurement, which were gradual improvement based on time. On days 10 and 15 after skin excision, rats received CCS (0.2 mL of 500 mg/kg) had similarly repaired wound size in comparison to intrasite gel-treated rats (Figures 4 and 5). After 15 days of wound treatment, rats treated with 0.2 mL of 500 mg/kg CCS had significantly smaller wound areas and higher percentage of wound contraction in comparison to normal saline-treated rats and almost same as values for intrasite gel-treated rats (Table 1 and Figures 4 and 5).

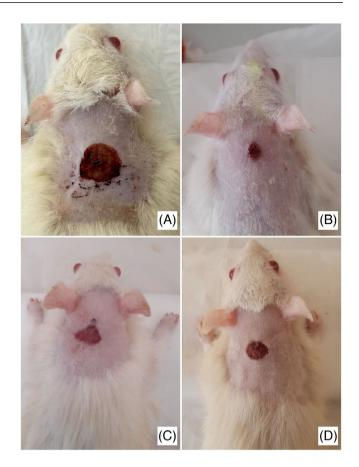

FIGURE 4 The dorsal neck injury on day 10 after excision. (A) Vehicle rats had 0.2 mL of normal saline; (B) rats treated with 0.2 mL of intrasite gel had smaller wound size compared to other groups; (C and D) rats treated topically with 0.2 mL of 250 and 500 mg/kg of CCS shows smaller wound size (mm²) and higher percentages of wound contraction in compare normal saline-treated rats.

3.2.2 | Histopathological effect of CCS on wound tissues

The repaired skin tissues were analyzed by different histopathological assays using different stains (H & E and Masson Trichrome). The normal saline-addressed rats (group A) had significantly decreased tissue granulation based on the microscopic observation of skin tissues stained by H & E. In comparison, wound tissues treated with intrasite gel (group B) or 0.2 mL of 250 (group C) and 500 mg/kg CCS (group D) showed higher repaired wounds, more collagen formation, more vascularization, and fewer inflammatory cells in their granulated tissues compared to vehicle rats (Figures 6 and 7). The repaired wound tissues from different treated rats showed various levels of dermal growth and collagen deposition based on Masson's trichrome technique. Rats who received topical application of normal saline had collagen rearrangement and significantly less regeneration of skin tissue in comparison to treated rats. Moreover, vehicle rats had increased inflammatory cells, important mediators of wound healing, which were dispersed all over the wound area with decreased granulated cells (immature skin),

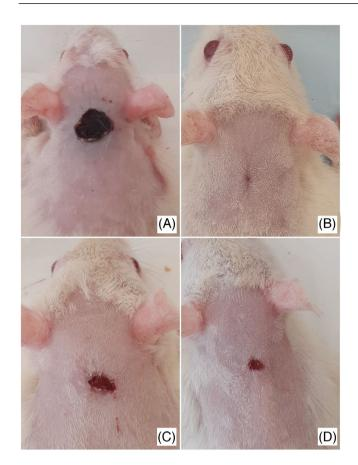

FIGURE 5 The dorsal neck injury on day 15th after excision. (A) Vehicle rats had 0.2 mL of normal saline; (B) rats treated with 0.2 mL of intrasite gel had smaller wound size compared to other groups; (C and D) rats treated topically with 0.2 mL of 250 and 500 mg/kg of CCS shows smaller wound size (mm²) and higher percentages of wound contraction in compare normal saline-treated rats. The estimated values of wound closure of 0.2 mL of 500 mg/kg CCS-treated rats were similar to intrasite gel-treated rats.

indicating less skin tissue regeneration consequently delays skin recovery. While CCS-treated rats had increased production and collage fiber deposition in a better-arranging format than that of normal rats, but very comparable to intrasite gel group (Figures 8 and 9).

3.2.3 | Effects of CCS on TGF- β 1 expression

The histopathological evaluation of the recovered skin tissues after 15 days of different treatments showed significantly various intensity of TGF-B1, denoting an extensive range of tissue remodeling and autoimmune transformation. Normal saline-treated rats expressed the lowest level of TGF- β 1 expression compared to that of all other treated rats. While rats received 0.2 mL of 250 and 500 mg/kg of CCS showed elevated TGF- β 1 expression in their recovered skin, which was more abundant than in the vehicle rats, but much comparable to that of intrasite gel-treated rats (Figure 10). The outcome indicates increased provoking effect of CCS on the growth and myofibroblast formation (facilitating angiogenesis and skin tissue repair).

Animal groups	SOD (U/mg protein)	CAT (µmmol/min/ mg protein)	MDA (nmol/mg protein
А	$3.36 \pm 0.20^{\circ}$	$22.83 \pm 1.49^{\circ}$	7.63 ± 0.16^{c}
В	8.033 ± 0.29^{a}	45.16 ± 1.72^{a}	$2.47\pm0.16^{\rm a}$
С	5.68 ± 0.11^{b}	$37.83 \pm 1.16^{\text{b}}$	3.58 ± 0.17^{b}
D	7.05 ± 0.258ª	39.66 ± 2.73^{b}	$2.73\pm0.12^{\text{a}}$

^aRats had normal saline.

^bRats had topical treatment of intrasite gel (reference).

^{c.d}Rats had topical treatment of 250 and 500 mg/kg of CCS. Similar superscript on values within same column indicate non-significant at P < 0.05.

3.2.4 | Effect of CCS on antioxidants and MDA

The endogenous antioxidants in wound tissue homogenates were found in different concentrations, which were significantly different between vehicle rats compared to treated rats. Rats who received gum acacia (vehicle) had the lowest tissue antioxidant enzymes (SOD and CAT), indicating severe oxidative stress due to increased ROS formation. However, rats treated with intrasite gel or CCS showed increased levels of tissue antioxidants than in the vehicle rats. CCS treatment (500 mg/kg) caused significant up-regulation of SOD (7.05 U/mg) and CAT (39.66 μ m mol/min/mg), which were more than that (3.36 U/mg and 22.83 μ m mol/min/mg, respectively) of normal saline-treated rats. The lipid peroxidation level (MDA) was found significantly elevated in gum acacia-treated rats, causing further oxidative stress-related damage and delaying the wound healing process. While, rats who received topical treatment of intrasite gel or 500 mg/kg CCS showed reduced MDA (2.47, 2.73 nmol/mg, respectively) levels in their wound tissues than 7.63 nmol/mg in the vehicle rats. The outcome suggests noticeable antioxidant potentials and ameliorative actions of CCS against lipid peroxidation in skin tissues in rats (Table 2).

3.2.5 | CCS effects on hydroxyprolyine

The present results showed a statistically different level of hydroxyproline (major amino acid of collagen) in recovered skin tissues obtained from experimental rats (Figure 11A-D). Vehicle (gum acacia) rats showed the lowest concentration (34.5 mg/g) of hydroxyproline, indicating reduced collagen fibers in regenerated tissues. The intrasite gel-treated rats had a significant up-regulation (82.5 mg/g) of hydroxyproline, which was expected because of provoking action on cellular proliferation and collagen formation compared to reduced collagens in vehicle rats. Rats treated with 0.2 mL of 500 mg/kg CCS (Figure 11) showed very comparable values to that of reference rats and significantly higher levels (71.65 mg/g) of hydroxyproline than (34.5 mg/g) in the vehicle rats, indicating more collagen fibers, thus faster wound healing actions. Data analysis also found a non-significant difference

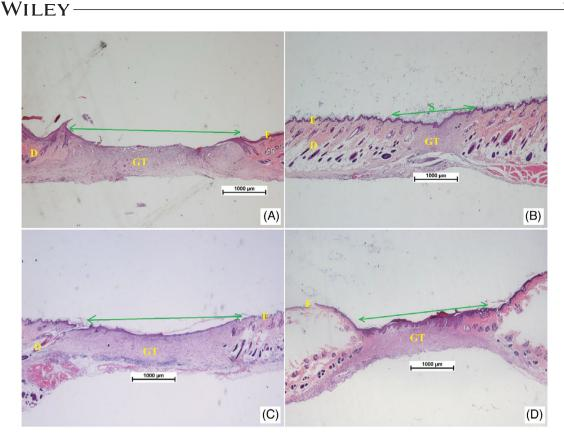

8 of 14

FIGURE 6 Microscopic appearance (high magnification) of injured skin tissues on day 15 after surgery. (A) Rats had 0.2 mL of normal saline revealed increased wound area; (B) rats had 0.2 mL of intrasite gel revealed smaller wound size compared to other groups; (C and D) rats treated topically with 0.2 mL of 250 and 500 mg/kg of CCS had moderate to small wound area in compare to normal saline-treated rats. Green arrow, closure area of wound closure; S, scab; GT, granulation tissue; E, epidermis (H&E stains, 2×).

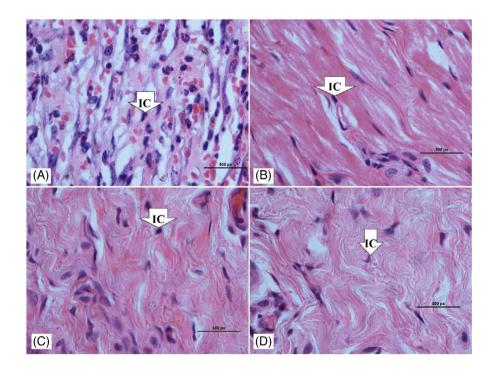

FIGURE 7 Microscopic appearance (high magnification) of injured skin tissues on day 15 after surgery. (A) Rats had 0.2 mL of normal saline increased inflammatory cells (IC) and reduced fibroblast infiltration; (B) rats had 0.2 mL of intrasite gel revealed smaller wound size compared to other groups; (C and D) rats treated topically with 0.2 mL of 250 and 500 mg/kg of CCS had moderate to small wound area and reduced inflammatory cells in compare to normal saline-treated rats (H&E stains, 100×).

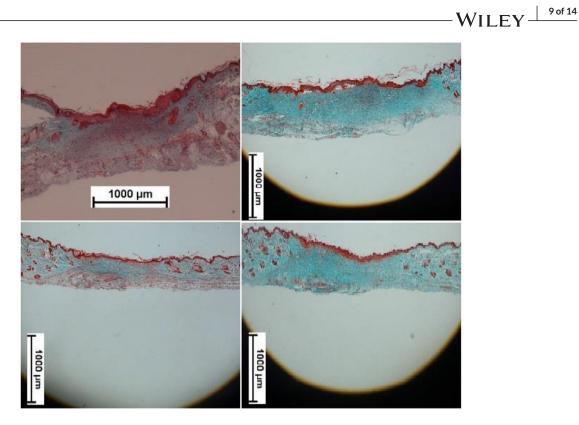

FIGURE 8 Microscopic observation of injured tissues stained on day 15 after excision in rats stained by Masson's Trichrome; (A) rats had 0.2 mL of normal saline shows highest wound size and reduced fibroblast, immaturity of the dermis, and reduced collagen deposition in their granulation tissue (GT). (B) rats treated topically with 0.2 mL of intrasite gel (100 mg/mL) showed significantly the lowest wound area and increased collagen deposition (deep green color). (C) rats received topically 0.2 mL of 250 mg/kg of CCS showed smaller wound area, moderate collagen content (moderate green color), and significantly increased dermal growth. (D) Rats addressed with 0.2 mL of 500 mg/kg of CCS showed increased wound closure, elevated fibroblast, more dermal maturation, and higher collagen content (green) in their GT. (Magnification 2×).

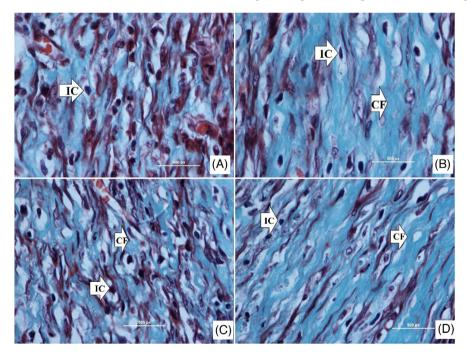

FIGURE 9 Microscopic appearance (High magnification) of injured skin tissues on day 15 after surgery (Masson's trichrome stain). (A) Vehicle rats had 0.2 mL of normal saline revealed increased wound area, increased inflammatory cells (arrows), less collage fiber, and fewer fibroblasts; (B) rats had 0.2 mL of intrasite gel revealed smaller wound size compared to other groups, had noticeably reduced wound area and less collagen deposition (deep green color); (C and D) rats treated topically with 0.2 mL of 250 and 500 mg/kg of CCS had moderate to small wound area in compare to normal saline-treated rats. CCS-treated rats showed significantly increased tissue collagen deposition (moderate green color) and fibroblasts proliferation, and less inflammatory cells (Magnification 100×).

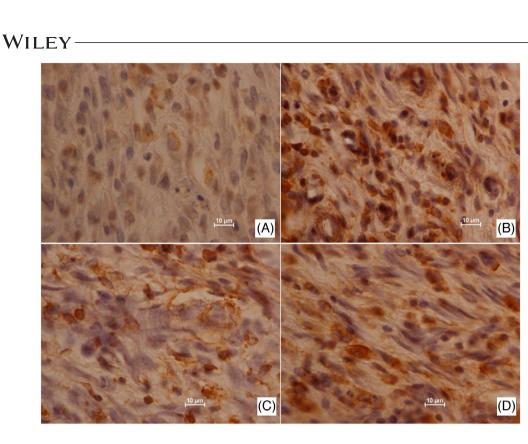

FIGURE 10 Microscopic appearance (High magnification) of injured skin tissues expressing different TGF- β 1 intensity on day 15 after excision. (A) Vehicle rats had 0.2 mL of normal saline revealed reduced expression of TGF- β 1 represented by very light brown stain; (B) rats had 0.2 mL of intrasite gel had highest TGF- β 1 expression (intense brown color); (C and D) rats treated topically with 0.2 mL of 250 and 500 mg/kg of CCS had moderate to small wound area in compare to normal saline-treated rats. CCS-treated rats showed significantly increased expression of TGF- β 1 (intense brown color tissues), denoting higher tissues regeneration in healed skin area in compare to normal saline-treated rats (Magnification 100×).

between rats that received 0.2 mL of 250 mg/kg CCS and positive control (vehicle) rats.

10 of 14

The pharmaceutical industry still lacks a novel therapeutic capable of accelerating the curing process of skin injury without any side effects. The available skin pharmaceuticals applied for wound healing comprise only 1%-3% of the medicines mentioned in Western pharmacopoeias; by comparison, the same percentage of medicinal plants have been utilized for the same purpose.³⁷ Ethnopharmacological investigation on traditional medicinal plants may discover new and active ingredients with therapeutic potentials of wound healing.¹³

The toxic effect of medicinal plants and their natural ingredients is considered one of the main drawbacks associated with utilizing them as a treatment for human disorders.³⁸ In the present work, the acute toxicity test of methanolic extracts (2 and 5 g/kg) of CCS revealed the absence of any noticeable change in the appurtenance or physiology of rats without any mortality record after two weeks of supplementation. Moreover, histopathological and biochemical evaluations revealed comparable results between normal control and CCS-treated rats. Accordingly, researchers reported the safety of ingesting 2 g/kg of a methanolic extract of CCS to mice with zero mortality record even after the experimental period.³⁹ Similarly, numerous research data have been published declaring non-significant toxic effects of ingesting (2-5 g/kg) CCS in rats.^{22,40,41}

The provoking action in wound healing process is commonly evaluated by two techniques, incisional and excisional. The present study applied a full-thickness excisional wound procedure to evaluate the wound-curing efficacy of CCS. The vehicle group showed common stiff wounds with dark brown scabs, characterized by the largest wound area, early epithelialization, and reduced closure percentages. While a topical application of CCS on excisional wounds promoted wound contraction and epithelialization represented by a higher wound closure percentage compared to the vehicle group. The epidermal layers in CCS-treated rats produced around the wound area were thicker than that of the vehicle group, thereby preventing further tissue damage by coating the area around the wounded skin.³⁴ The histological profile of wounded tissues from CCS-treated rats demonstrated a well-organized granulation of tissues and newly vascularization and significantly less inflammatory mediators than in the untreated vehicle group. The microscopic observation of regenerated tissues, colored by H&E and Mason Trichoma stains, revealed noticeable tissue regeneration enhanced by the topical application of CCS, which was by the previous outcomes of wound-curing effects of CCS extracts.²⁴ Similarly, researchers have shown the wound-healing potentials of CCS obtained from a variety of medicinal plants.⁴²⁻⁴⁴

The TGF- β 1 is a well-known multifunctional polypeptide factor considered an important mediator of tissue regeneration (angiogenesis) and faster wound repair because of its modulatory action on

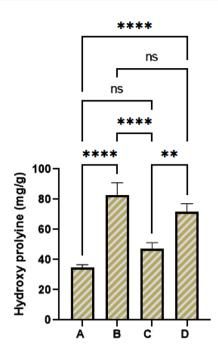

FIGURE 11 Effect of CCS on the hydroxyproline content in homogenate skin. (A) Rats had normal saline; (B) rats had topical treatment of intrasite gel (reference); (C and D) rats had topical treatment of 250 and 500 mg/kg of CCS. There were significantly higher HXP levels in skin tissues of intrasite gel and CCS-treated rats, aiding in higher collagen formation and a faster wound closure process.

the ECM proliferation and regeneration by modulating the mesenchymal cell growth.⁴⁵ Recent decades witnessed tremendous research data explaining the molecular mechanism of TGF β , which is regulated by many receptor-ligand interactions and intracellular mechanisms.⁴⁶ Previous findings showed that TGF β 1 cytokine can have an inhibitory effect on cellular proliferation (epithelial cells), on the other hand, it may induce proliferation process and ECM deposition in other cells (mesenchymal cells).⁴⁷ In case of wound healing stress, synthesis and release of TGF β 1 proteins increased dramatically enhance the release of inflammatory mediators thereby aiding in faster wound contraction.³⁵ Therefore, any modulation in the expression and mechanisms of TGF β 1 protein can have different effects on wound contraction. As the level of these proteins increases in the wound bed, TGF β 1 can be considered a major contributor to cell survival and tissue regeneration within curing wounds.⁴⁸

In our study, the immunohistochemical analysis revealed that untreated vehicle rats expressed less TGFB1 intensity in their wound tissue sections represented by a very light brown color. Contrarily, rats that received topically CCS (250 and 500 mg/kg) showed elevated TGFB1 expression in their sectioned wound tissues shown by intense brown color, very comparable to intrasite gel-treated rats. The outcomes denote the efficacy of CCS in the up-regulation of TGFB1 proteins in wounded skin which promoted the wound-curing process. Accordingly, researchers revealed the efficacy of CCS extracts in the augmentation of immunohistochemical proteins.⁴¹ Moreover, supplementation (200 mg/kg) of CCS to a hypertensive rat model in a nine-week experimental trial caused significant augmentation of immunohistochemical (Bax/Bcl-2) proteins, which are apoptotic proteins capable of regulating the oxidative stress and various inflammatory process.⁴⁹

The wound repair accompanied with skin ischemia, which promotes the initiation of ROS by activated leukocytes in the wound area. As the action progresses, the increased free radicals' formation in the wound tissues stimulate inflammatory cytokine release which increases leukocyte infiltration (chemotaxis) and higher oxidative damage in these tissues. To prevent such consequences, the body produces antioxidant enzymes that will balance the produces free radicals in the injured tissues. However, in case of disease, antioxidants cannot fightback the tremendous reactive oxygen species which will consequently disrupt cellular structure and function leading to delayed wound recovery. Cells can have different antioxidant enzymes as their defense mechanism to eliminate the free radicals and prevent oxidative stress-related damage during stress conditions. The antioxidant enzymes (CAT, SOD, and GPx) comprise a major part of the antioxidant defense system of cells that can effectively ameliorated oxidative injury, thereby avoiding disorders associated with increased reactive oxygen species.⁵⁰ The SOD is major antioxidant that reduces risks of oxidative damage by the dismutation of O2- to H_2O_2 and O_2 . The catalase (CAT) enzyme is a well-known antioxidant that suppresses oxidative stress by changing H_2O_2 to H_2O and oxygen. Because overcrowding of H_2O_2 in cells can initiate a Fenton reaction, which generates more reactive oxygen reactive resulting in severe oxidative-related cellular damage. The methanolic extracts of CCS showed significant radical quenching actions represented by lower SOD and CAT levels in rat's tissue homogenate, thereby reducing the rate of oxidative damage which can have a devastating effect on wounded tissues and the wound process of wound curing. Accordingly, numerous investigators reported the antioxidant efficacy of CCS extracts in separate trials (in vivo and in vitro), which were linked with their phytochemical profiles (terpenes, phenolic, and flavonoids).^{19,51,52}

The elevation of free radicles and increased rate of oxidative stress can generate a process called lipid peroxidation, which is a series of lipid degradation processes that can have a destructive effect on the cell organelles and can increase membrane permeability, altering collagen metabolism, proliferation of fibroblast, and easy access of keratinocyte. The lipid peroxidation in damaged skin tissues near can have inhibitory action on the production of endothelial growth factor (vascularization), causing further delay in wound contraction. MDA is considered as reactive molecule and a precise indicator of lipid peroxidation that result from oxidation of polyunsaturated fatty acids. The present data showed elevated MDA levels of MDA in homogenate tissues from normal saline-treated rats. While rats receiving intrasite gel or methanolic extracts of CCS had significantly reduced values of MDA, denoting antioxidant potentials of these agents against oxidative damages that would otherwise delay the wound healing process. Accordingly, studies have shown that ingestion of CCS extracts caused a significant reduction of lipid peroxidation (lower MDA levels) in animal models had chemical-mediated oxidative stress.52-54

$\frac{12 \text{ of } 14}{2} WIL$

A healing tissue in repaired wounds produces increased collagen protein, as one of the essentials required for tissue regeneration and for the final two stages of wound repair. 4-Hydroxyproline (HXP) is the main amino acid of collagen that comprises nearly 13.5% of its amino acid content which allows collagen twisting helix to maintain its integrity and structural stability.⁵⁵ Researchers have repeatedly confirmed that the faster the wound contraction can be associated with the higher the HXP formation. In the case of our study, vehicle rats had the lowest level of HXP because they did not receive any treatments. While, CCS-treated rats had significantly elevated HXP values in their wound tissue homogenates, denoting higher collagen content that why they had higher wound closure percentages. This outcome was supported by the previous reports, which indicated the phytochemical contents (p-mentha-1,4,-dien-7-al, cumin aldehyde, and terpenoid) of CCS that could be associated with its stimulatory effects on the collagen synthesis process in the wound tissues.^{56,57}

4 CONCLUSION

The present investigation aimed to appraise the wound recovery potentials of methanolic extracts of CCS in rats. The toxicity evaluation of CCS showed absence of abnormal alteration, physiological change or even death in rats ingested with methanolic extract of CCS. CCS treatment caused significant provoking of wound contraction and noticeably increased the wound closure percentages, more efficiently at 500 mg/kg based on histological (H&E and Mason Trichoma), immunohistochemical, biochemical, and hydroxyproline evaluations of recovered wound tissues. The present study's limitation includes animal housing shortage and low budget. Therefore, future studies are required to analyze the molecular aspects of CCS associated with the mechanism of wound healing.

ACKNOWLEDGMENTS

The authors extend their appreciation to Researchers Supporting Project number (RSP2024R119), King Saud University, Riyadh, Saudi Arabia for funding this work.

CONFLICT OF INTEREST STATEMENT

The authors declare no conflicts of interest.

ETHICS STATEMENT

The laboratory handling of animal rats was following the international regulations for animal care set by National scientific instructions.⁵⁸ The study protocol approved by ethical committee of Tishk international University (No. 2, 11/12/2023/M.A.A.)

DATA AVAILABILITY STATEMENT

Details regarding the current will be available on request from the corresponding author (Ahmed A.j. Jabbar).

ORCID

Ahmed A. J. Jabbar D https://orcid.org/0000-0001-9689-4018

REFERENCES

- Hou B, Qi M, Sun J, et al. Preparation, characterization and wound healing effect of vaccarin-chitosan nanoparticles. *Int J Biol Macromol.* 2020;165:3169-3179. doi:10.1016/j.ijbiomac.2020.10.182
- Kaur G, Narayanan G, Garg D, Sachdev A, Matai I. Biomaterials-based regenerative strategies for skin tissue wound healing. ACS App Bio Mat. 2022;5:2069-2106.
- Peng W, Li D, Dai K, et al. Recent progress of collagen, chitosan, alginate and other hydrogels in skin repair and wound dressing applications. *Int J Biol Macromol.* 2022;208:400-408.
- Nilforoushzadeh MA, Torkamaniha E, Dahmardehei M, et al. Treatment of superficial and deep partial width second degree burn's wound with allogeneic cord blood platelet gel Skin Res Technol. 2023;29:e13471. doi:10.1111/srt.13471
- 5. Sen CK. Human wounds and its burden: an updated compendium of estimates. *Adv Wound Care*. 2019;8:39-48.
- Nussbaum SR, Carter MJ, Fife CE, et al. An economic evaluation of the impact, cost, and medicare policy implications of chronic nonhealing wounds. *Value Health.* 2018;21:27-32.
- Laelago T, Yohannes T, Lemango F. Prevalence of herbal medicine use and associated factors among pregnant women attending antenatal care at public health facilities in Hossana Town, Southern Ethiopia: facility based cross sectional study. *Arch Pub Health* . 2016;74: 1-8.
- Jarić S, Kostić O, Mataruga Z, et al. Traditional wound-healing plants used in the Balkan region (Southeast Europe). J Ethnopharmacol. 2018;211:311-328.
- 9. Jin Y, Meng M, Zhang Y, et al. Comparative study on the efficacy of PRP gel and UC-MSCs gel as adjuvant therapies in the treatment of DFU wounds. *Skin Res Technol.* 2024;30:e13549. doi:10.1111/srt.13549
- Jabbar AA, Abdullah FO, Hassan AO, et al. Ethnobotanical, phytochemistry, and pharmacological activity of onosma (boraginaceae): an updated review. *Molecules*. 2022b;27:8687.
- Almoshari Y. Medicinal plants used for dermatological disorders among the people of the kingdom of Saudi Arabia: a narrative review. Saudi J Biol Sci. 2022;29:103303.
- Nadaf M, Amiri MS, Joharchi MR, et al. Ethnobotanical diversity of trees and shrubs of Iran: a comprehensive review. Int J Plant Biol . 2023;14:120-146.
- Mati E, De Boer H. Ethnobotany and trade of medicinal plants in the Qaysari Market, Kurdish Autonomous Region, Iraq. J Ethnopharmacol. 2011;133:490-510. doi:10.1016/j.jep.2010.10.023
- Kawarty AMAMA, Behçet L, Çakilcioğlu U. An ethnobotanical survey of medicinal plants in ballakayati (Erbil, north Iraq). *Turkish J Botany*. 2020;44:345-357. doi:10.3906/bot-1910-39
- Galalaey AMK, Shaban MA, Rasul KMA, et al. Ethnobotanical study of some wild edible plants in Hujran Basin, Kurdistan Region of Iraq. *Zanco J Pure App Sci.* 2021;33:19-30.
- HamadAmin BA, Khwarahm NR. Mapping impacts of climate change on the distributions of two endemic tree species under socioeconomic pathway scenarios (SSP). Sustainability. 2023;15:5469-5494.
- Srinivasan K. Cumin (*Cuminum cyminum*) and black cumin (Nigella sativa) seeds: traditional uses, chemical constituents, and nutraceutical effects. *Food Qual Saf*. 2018;2:1-16. doi:10.1093/fqsafe/fyx031
- Lakshmanan G, Selvam R, Altemimi AB, et al. Phytochemical screening of ethanolic extracts of *Cuminum cyminum* L. seeds along with the evaluation of antidiabetic properties by molecular docking approach. *Nat Prod Res.* 2023;37:681-686. doi:10.1080/14786419.2022.2078973
- 19. Mughal SS. A review on potential antioxidant effects of Cumin (*Cuminum cyminum*), phytochemical Profile and its uses. *Authorea Preprints*. 2022.
- 20. Belal AA, Ahmed FBM, Ali Ll. Antibacterial activity of *Cuminum cyminum* L. oil on six types of bacteria. *Am J BioSci.* 2017;5:70-73.
- Nadeem M, Riaz A. Cumin (Cuminum cyminum) as a potential source of antioxidants. Pak J Food Sci. 2012;22:101-107.

- 22. Kaur G, Upadhyay N, Tharappel LJP, Invally M. Pharmacodynamic interaction of cumin seeds (*Cuminum cyminum* L.) with glyburide in diabetes. *J Complement Integr Med* . 2019;16:20180080.
- Kang N, Yuan R, Huang L, et al. Atypical nitrogen-containing flavonoid in the fruits of cumin (*Cuminum cyminum* L.) with anti-inflammatory activity. J Agric Food Chem. 2019;67:8339-8347.
- 24. Patil DN, Kulkarni AR, Shahapurkar AA, Hatappakki BC. Natural cumin seeds for wound healing activity in albino rats. *Int J Biol Chem.* 2009;3:148-152.
- Allaq AA, Sidik NJ, Abdul-Aziz A, Ahmed IA. Cumin (*Cuminum cyminum* L.): A review of its ethnopharmacology, phytochemistry. *Biomed Res Ther*. 2020;7:4016-4021.
- 26. Demir S, Korukluoglu M. A comparative study about antioxidant activity and phenolic composition of cumin (Cuminum cyminum L.) and coriander (Coriandrum sativum L.). 2020.
- Jabbar AAJ, Mothana RA, Ameen Abdulla M, et al. Mechanisms of anti-ulcer actions of Prangos pabularia (L.) in ethanol-induced gastric ulcer in rats. Saudi Pharm J 2023c;31:101850. doi:10.1016/j.jsps.2023. 101850
- Henderson VC, Kimmelman J, Fergusson D, Grimshaw JM, Hackam DG Threats to validity in the design and conduct of preclinical efficacy studies: a systematic review of guidelines for in vivo animal experiments. *PLoS Med.* 2023;10:e1001489.
- 29. Guideline O. 423. Acute oral toxicity-acute toxic class method. OECD Guidelines for the Testing of Chemicals. 2001.
- Abdul-Aziz Ahmed K, Jabbar AAJ, Abdulla MA, et al. Mangiferin (mango) attenuates AOM-induced colorectal cancer in rat's colon by augmentation of apoptotic proteins and antioxidant mechanisms. *Sci Rep.* 2024;14:813-828. doi:10.1038/s41598-023-50947-y
- Jabbar AAJ, Alamri ZZ, Abdulla MA, et al. Boric acid (boron) attenuates AOM-induced colorectal cancer in rats by augmentation of apoptotic and antioxidant mechanisms. *Biol Trace Elem Res.* 2023b;202:2702-2719. doi:10.1007/s12011-023-03864-0
- 32. Osman Mahmud S, Hamad Shareef S, Jabbar AAJ, Hassan RR, Jalal HK, Abdulla MA. Green synthesis of silver nanoparticles from aqueous extract of tinospora crispa stems accelerate wound healing in rats. *Int J Low Extrem Wounds* . 2022;2022:15347346221133627. doi:10.1177/15347346221133627
- Osman S, Amin Z. The effect of vitamin K on the wound healing process in rat skin achieved by common wound dressing agents. *Zanco J Med Sci* . 2020;24: 10:doi:10.15218/zjms.2020.014
- Jabbar AAJ, Abdul-Aziz Ahmed K, Abdulla MA, et al. Sinomenine accelerate wound healing in rats by augmentation of antioxidant, anti-inflammatory, immunuhistochemical pathways. *Heliyon*. 2024;10:e23581. doi:10.1016/j.heliyon.2023.e23581
- Eid BG, Alhakamy NA, Fahmy UA, et al. Melittin and diclofenac synergistically promote wound healing in a pathway involving TGF-β1. *Pharmacol Res.* 2022;175:105993.
- Agour A, Mssillou I, Es-Safi I, et al. The antioxidant, analgesic, anti-inflammatory, and wound healing activities of Haplophyllum tuberculatum (Forsskal) A. Juss aqueous and ethanolic extract. *Life*. 2022;12:1553.
- Anand U, Tudu CK, Nandy S, et al. Ethnodermatological use of medicinal plants in India: From ayurvedic formulations to clinical perspectives-a review. *J Ethnopharmacol*. 2022;284:114744.
- Almaimani G, Jabbar AAJ, Ibrahim IAA, et al. Anise (*Pimpinella anisum* L.) attenuates azoxymethane-induced colorectal cancer by antioxidant, anti-inflammatory, and anti-apoptotic pathways in rats. *Environ Sci Pollut Res.* 2024;31:4439-4452. doi:10.1007/s11356-023-31349-z
- Keyhani A, Kareshk AT, Oliaei RT, Mahmoudvand H. Protoscolicidal effects and acute toxicity of essential oil and methanolic extract of *Cuminum cyminum* seeds. *Marmara Pharm J.* 2017;21:551-557.
- Bhat SP, Rizvi W, Kumar A. Effect of Cuminum cyminum L. seed extracts on pain and inflammation. J Nat Remedies. 2014;14:186-192.

- Haddad B, Bidgolia SA, Qomic M, Asgarpanaha J. Organ toxicity and estrogen like effects of *Cuminum cyminum* L seed essential oil: a hormonal, histopathological and immunohistochemical study in female mice. J Pharm Sci. 2018;4:1-11.
- Raghuwanshi N, Kumari P, Srivastava AK, et al. Synergistic effects of Woodfordia fruticosa gold nanoparticles in preventing microbial adhesion and accelerating wound healing in Wistar albino rats in vivo. *Mater Sci Eng C*. 2017;80:252-262.
- Hu X, Ahmeda A, Zangeneh MM. Chemical characterization and evaluation of antimicrobial and cutaneous wound healing potentials of gold nanoparticles using Allium saralicum RM Fritsch. *Appl Organomet Chem.* 2020;34:e5484.
- Korani S, Rashidi K, Hamelian M, et al. Evaluation of antimicrobial and wound healing effects of gold nanoparticles containing Abelmoschus esculentus (L.) aqueous extract. *Bioinorg Chem Appl.* 2021;2021:7019130.
- Abood WN, Bradosty SW, Shaikh FK, et al. Garcinia mangostana peel extracts exhibit hepatoprotective activity against thioacetamideinduced liver cirrhosis in rats. J Funct Foods. 2020;7:104200. doi:10. 1016/j.jff.2020.104200
- Lodyga M, Hinz B. TGF-β1-a truly transforming growth factor in fibrosis and immunity. In: Seminars in cell & developmental biology. pp. 123-139. Elsevier. 2020.
- 47. Zhu SM, Park YR, Seo SY, Kim IH, Lee ST, Kim SW. Parthenolide inhibits transforming growth factor β 1-induced epithelial-mesenchymal transition in colorectal cancer cells. *Intest Res.* 2019;17:527-536.
- Zhang Q, Ye W, Liu Y, et al. S-allylmercapto-N-acetylcysteine ameliorates pulmonary fibrosis in mice via Nrf2 pathway activation and NF-κB, TGF-β1/Smad2/3 pathway suppression. *Biomed Pharmacother*. 2023;157:114018.
- 49. Kalaivani P, Saranya RB, Ramakrishnan G, et al. *Cuminum cyminum*, a dietary spice, attenuates hypertension via endothelial nitric oxide synthase and NO pathway in renovascular hypertensive rats. *Clin Exp Hypertens*. 2013;35:534-542.
- Jabbar AA, Ibrahim IAA, Abdullah FO, Aziz KF, Alzahrani AR, Abdulla MA. Chemopreventive effects of onosma mutabilis against azoxymethane-induced colon cancer in rats via amendment of Bax/Bcl-2 and NF-xB signaling pathways. *Curr Issues Mol Biol.* 2023a;45:885-902.
- 51. Yilmaz E, Gul M. Effects of dietary supplementation of cumin (*Cuminum cyminum* L.) essential oil on expression of genes related to antioxidant, apoptosis, detoxification, and heat shock mechanism in heat-stressed broiler chickens. *Anim Biotechnol.* 2022;34:27.
- Yilmaz E, Gul M. Effects of cumin (*Cuminum cyminum* L.) essential oil and chronic heat stress on growth performance, carcass characteristics, serum biochemistry, antioxidant enzyme activity, and intestinal microbiology in broiler chickens. *Vet Res Commun.* 2023;47:861-875.
- Shosha NNH, Fahmy NM, Singab ANB, Mohamed RW. Anti-ulcer effects of cumin (*Cuminum cyminum* L.), thyme (Thymus vulgaris L.), and caraway (Carum carvi L.) essential oils on peptic ulcer and ulcerative colitis models in rats. J Herbmed Pharmacol . 2022;11:389-400.
- Mozaffarinia A, Gol A, Mohammadzadeh A. Hepatoprotective properties of *Cuminum cyminum* seeds powder as post-treatment for acetaminophen-induced injury. J Adv Med Biomed Res. 2023;31:170-176.
- Alkreathy HM, Esmat A. Lycorine ameliorates thioacetamide-induced hepatic fibrosis in rats: emphasis on antioxidant, anti-inflammatory, and STAT3 inhibition effects. *Pharmaceuticals*. 2022;15:369. doi:10. 3390/ph15030369
- Amrutha DS, Joseph J, Vineeth CA, John A & Abraham A. Green synthesis of *Cuminum cyminum* silver nanoparticles: characterizations and cytocompatibility with lapine primary tenocytes. *J Biosci.* 2021;46:1-14.

WILEY

- 57. Karik U, Demirbolat I, Toluk Ö, Kartal M. Comparative study on yields, chemical compositions, antioxidant and antimicrobial activities of cumin (*Cuminum cyminum* L.) seed essential oils from different geographic origins. J Essent Oil-Bear Plants . 2021;24:724-735.
- 58. Garber J, Barbee R, Bielitzki J, et al. Guide for the care and use of laboratory animals. 2011. 10.17226/1291010.17226/12910

How to cite this article: Ahmed KAA, Jabbar AAJ, Galali Y, et al. Cumin (*Cuminum cyminum* L.) seeds accelerates wound healing in rats: Possible molecular mechanisms. *Skin Res Technol.* 2024;30:e13727. https://doi.org/10.1111/srt.13727